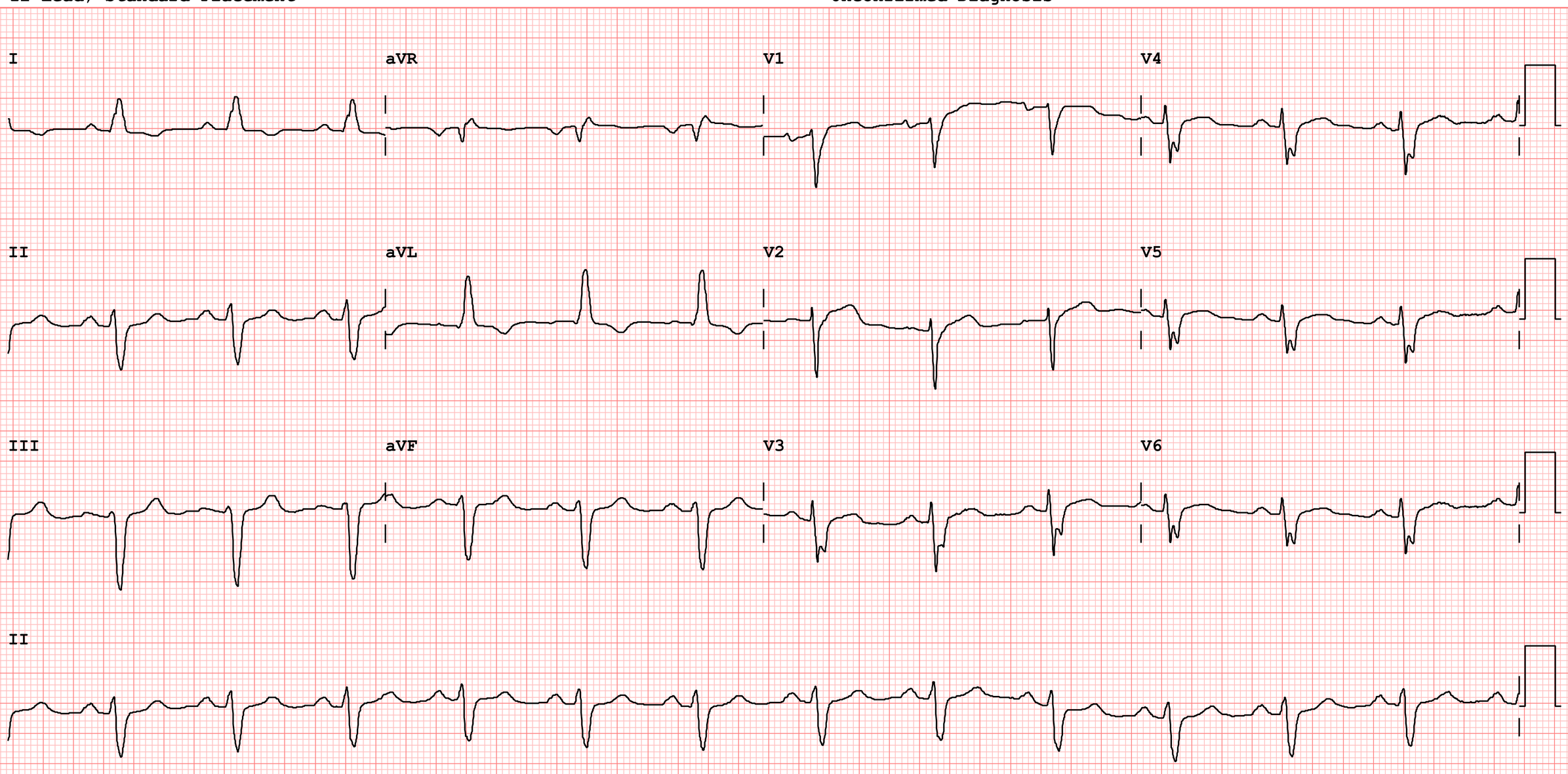
BEESUPAKA MOSES 27/03/2024 12:10:04

60 Years Male SRINIVASA HEART CENTRE,HNK,WGL.

Rate	77	. SINUS RHYTHM	normal P axis, V-rate 50- 99
RR	779	. PROBABLE LEFT ATRIAL ENLARGEMENT	P >50mS, <-0.10mV V1
PR	182	. NONSPECIFIC IVCD WITH LAD	QRSd >120mS & LAD
QRSD	138	. NONSPECIFIC T ABNORMALITIES, LATERAL LEADS	T <-0.10mV, I aVL V5 V6
QT	406	. BORDERLINE ST ELEVATION, LATERAL LEADS	ST >0.06mV, I aVL V5 V6
QTcB	460	. BASELINE WANDER IN LEAD(S) V1	
QTcF	441		
--AXIS--			
P	53		
QRS	-58		
T	107		

- ABNORMAL ECG -

12 Lead; Standard Placement Unconfirmed Diagnosis



Device: Speed: 25 mm/sec Limb: 10 mm/mV Chest: 10.0 mm/mV F 60~ 0.15-150 Hz 100B CL P?